Cours d'anatomie

Bassin

Bassin



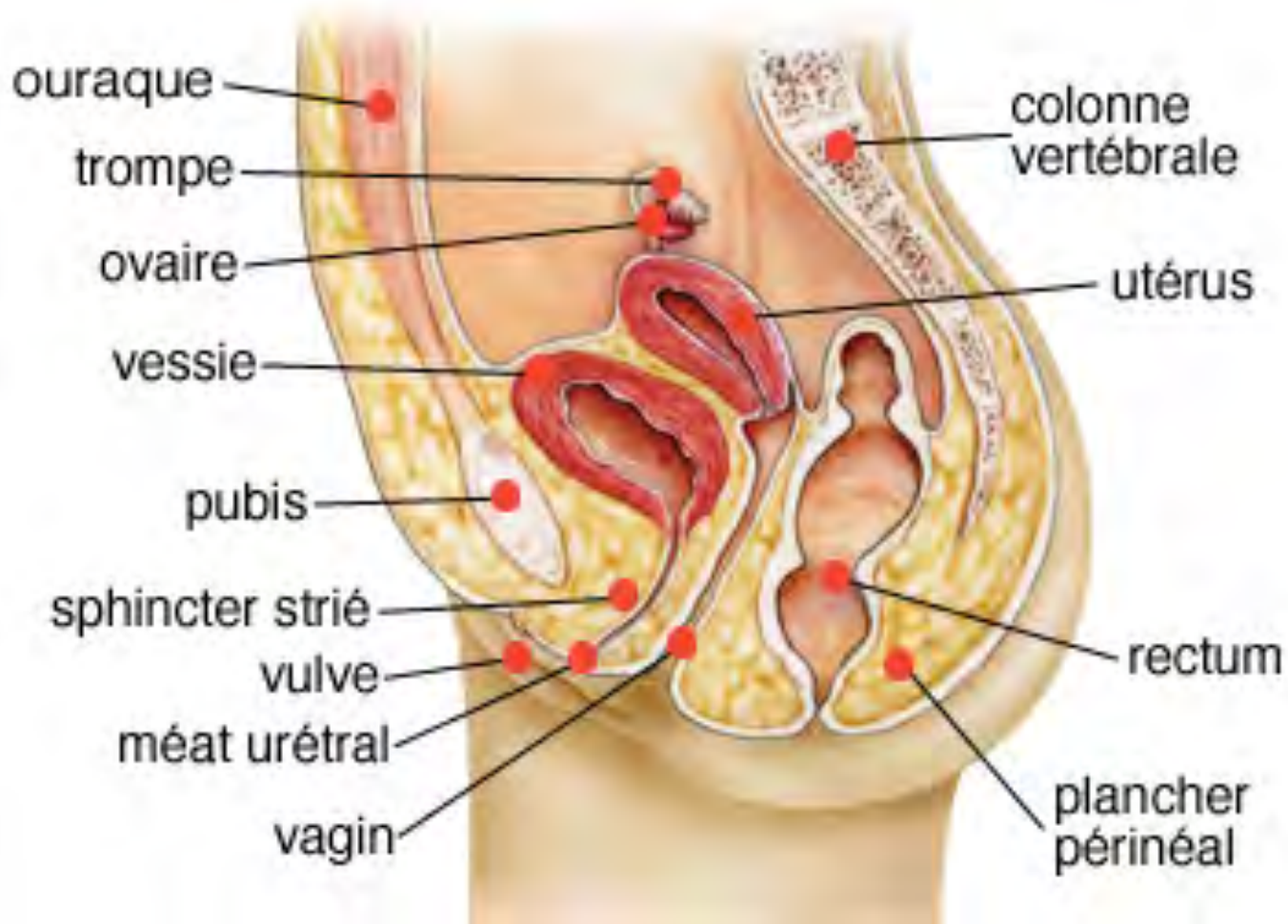

Bassin



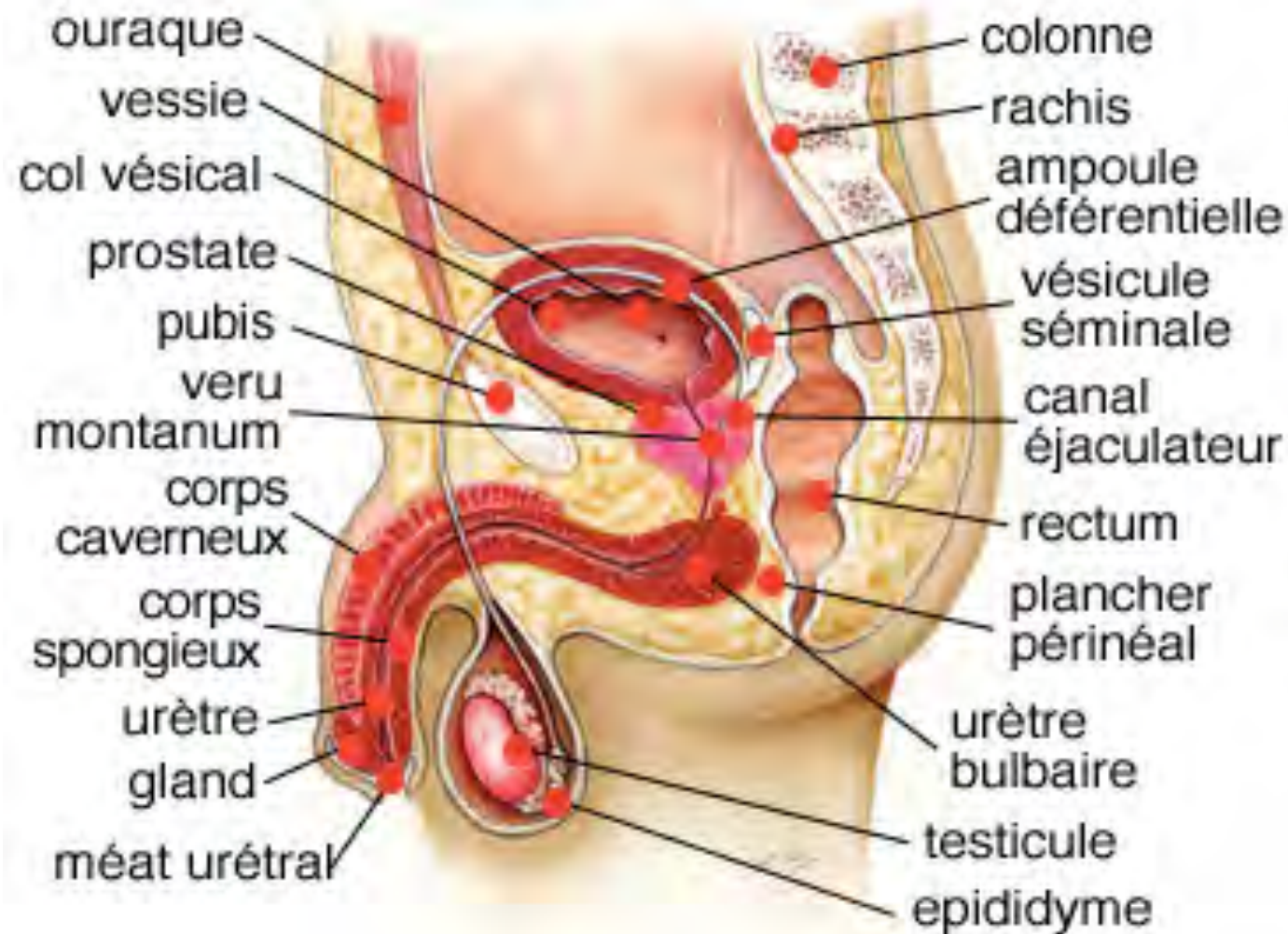

Vessie



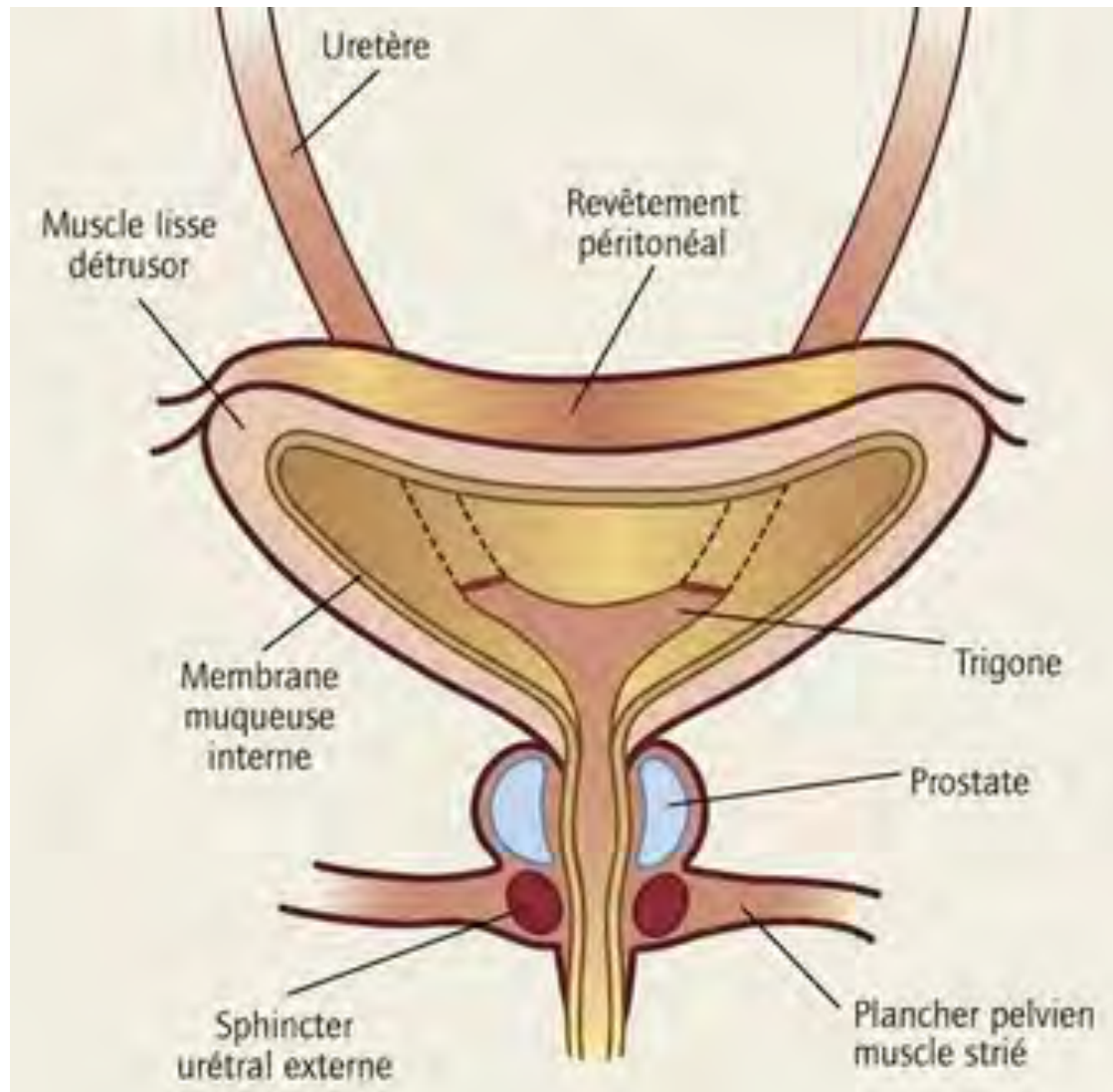

Vessie : vascularisation



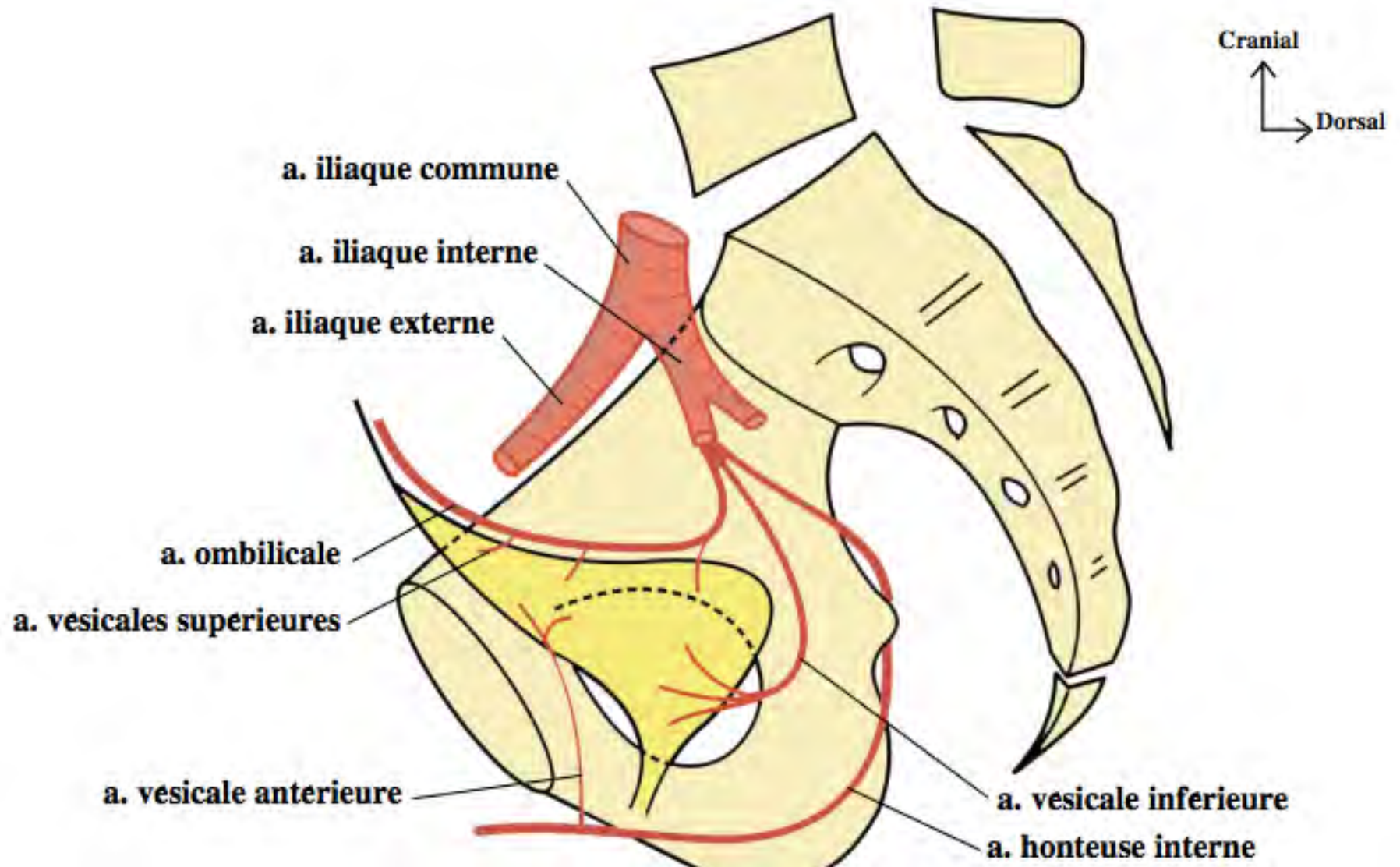

Vessie : vascularisation



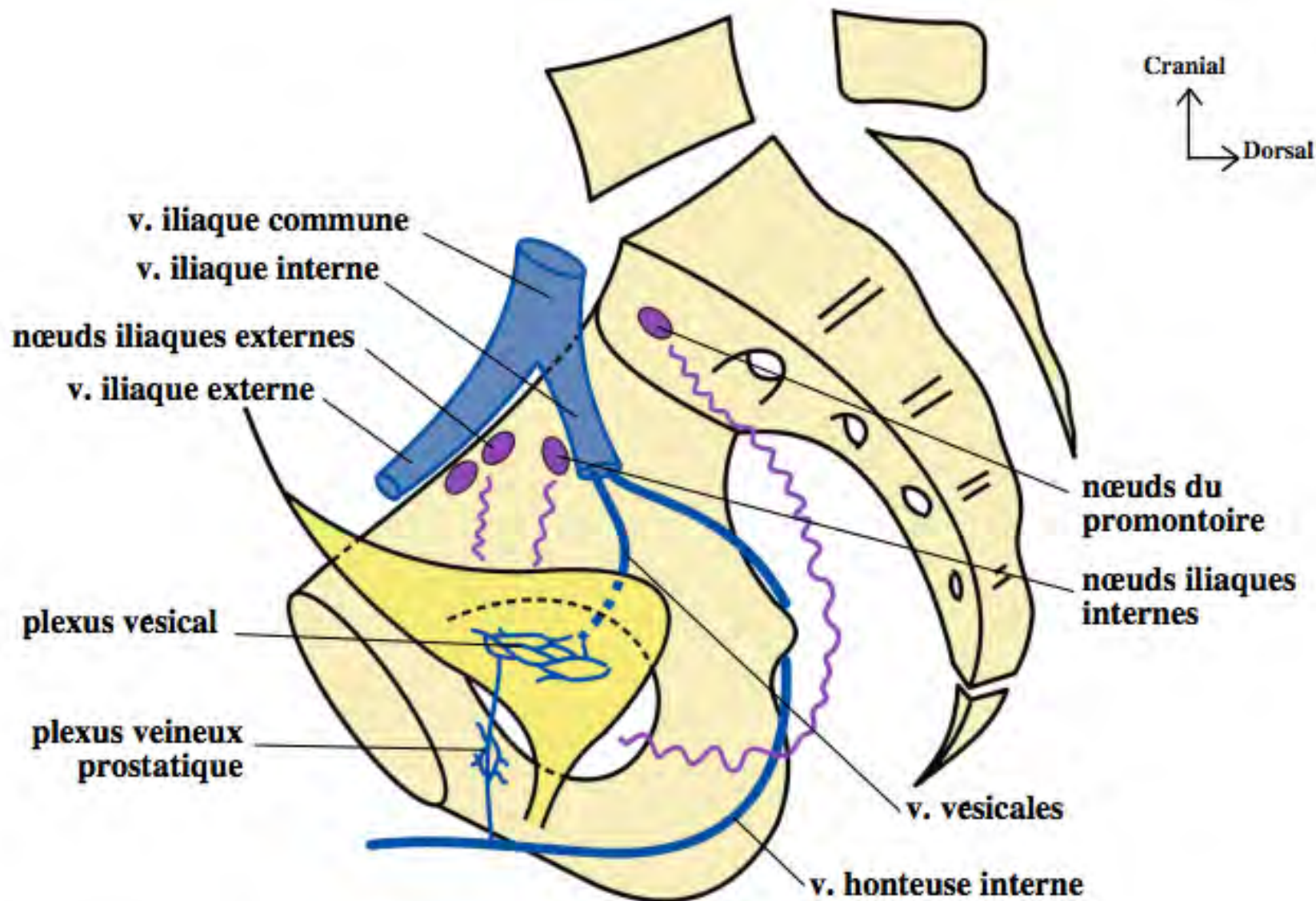

Rectum



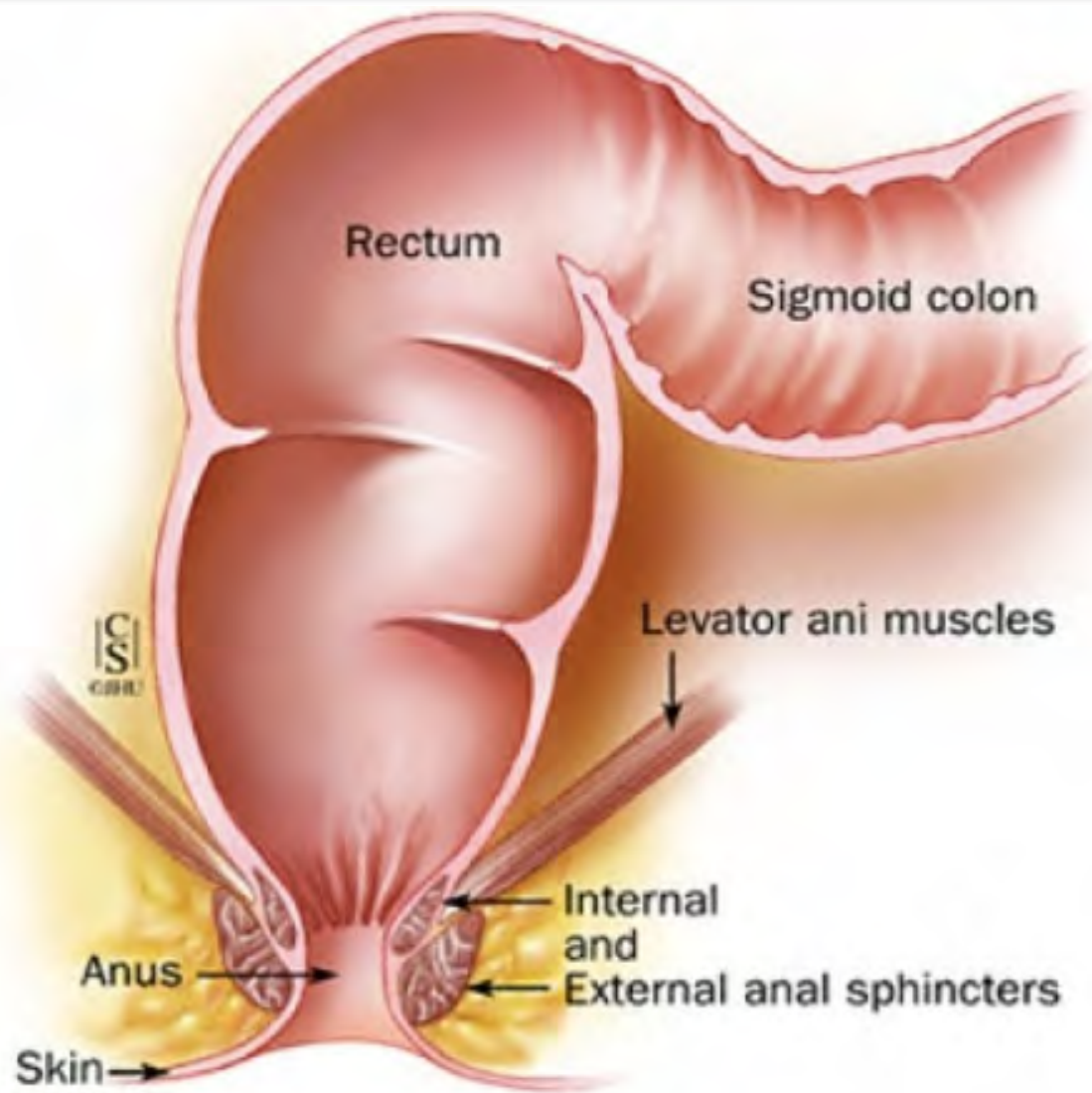

Rectum : vascularisation



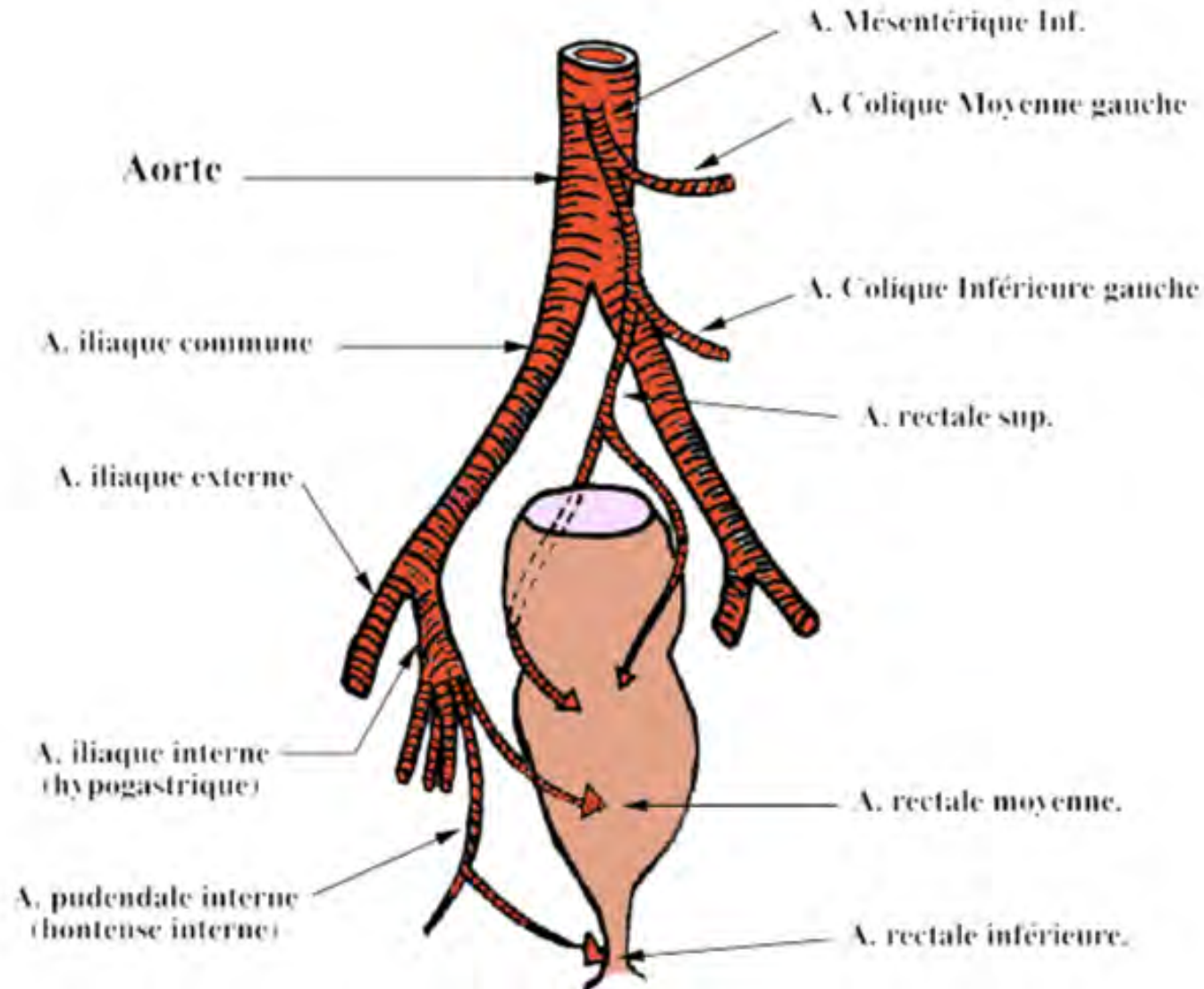

Rectum : innervation



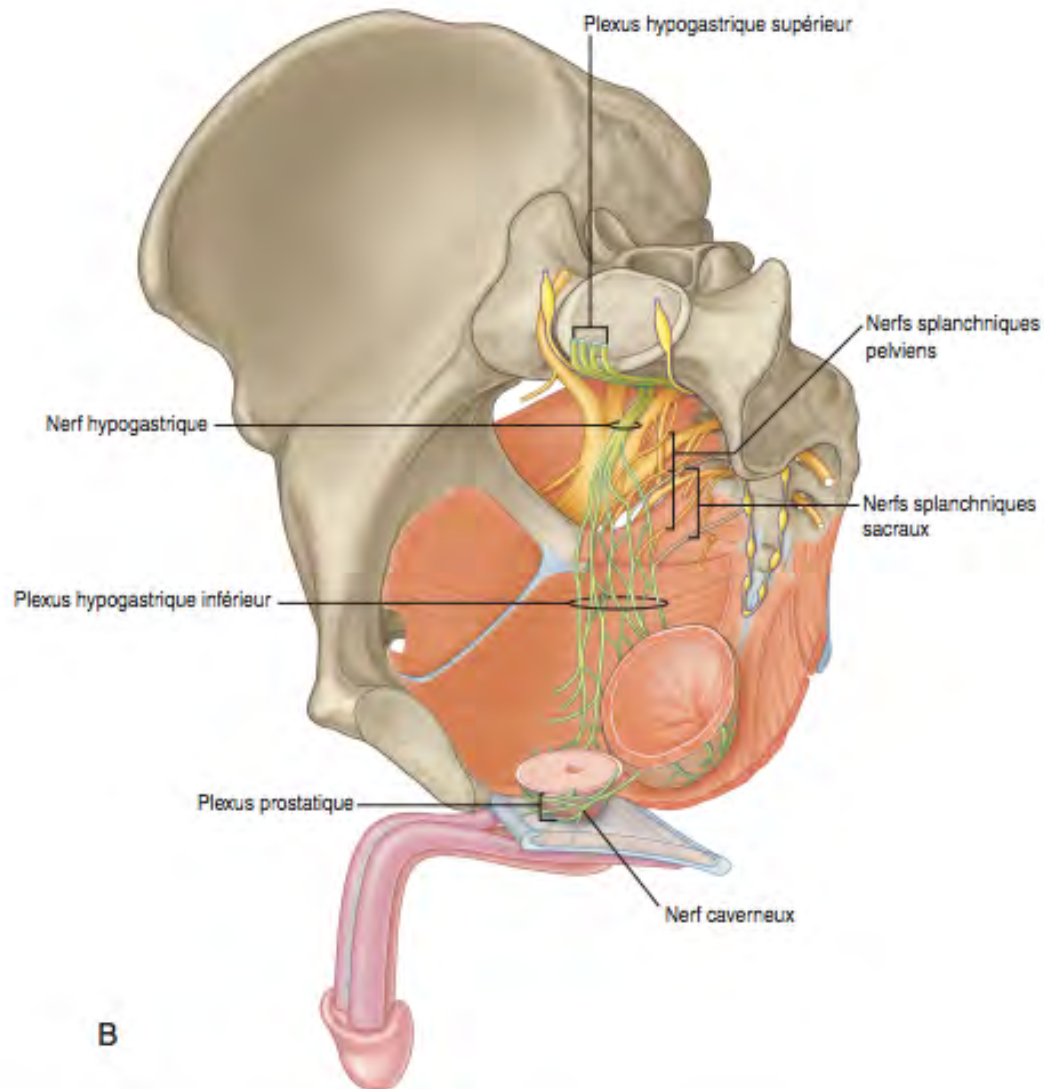

Appareil génital féminin



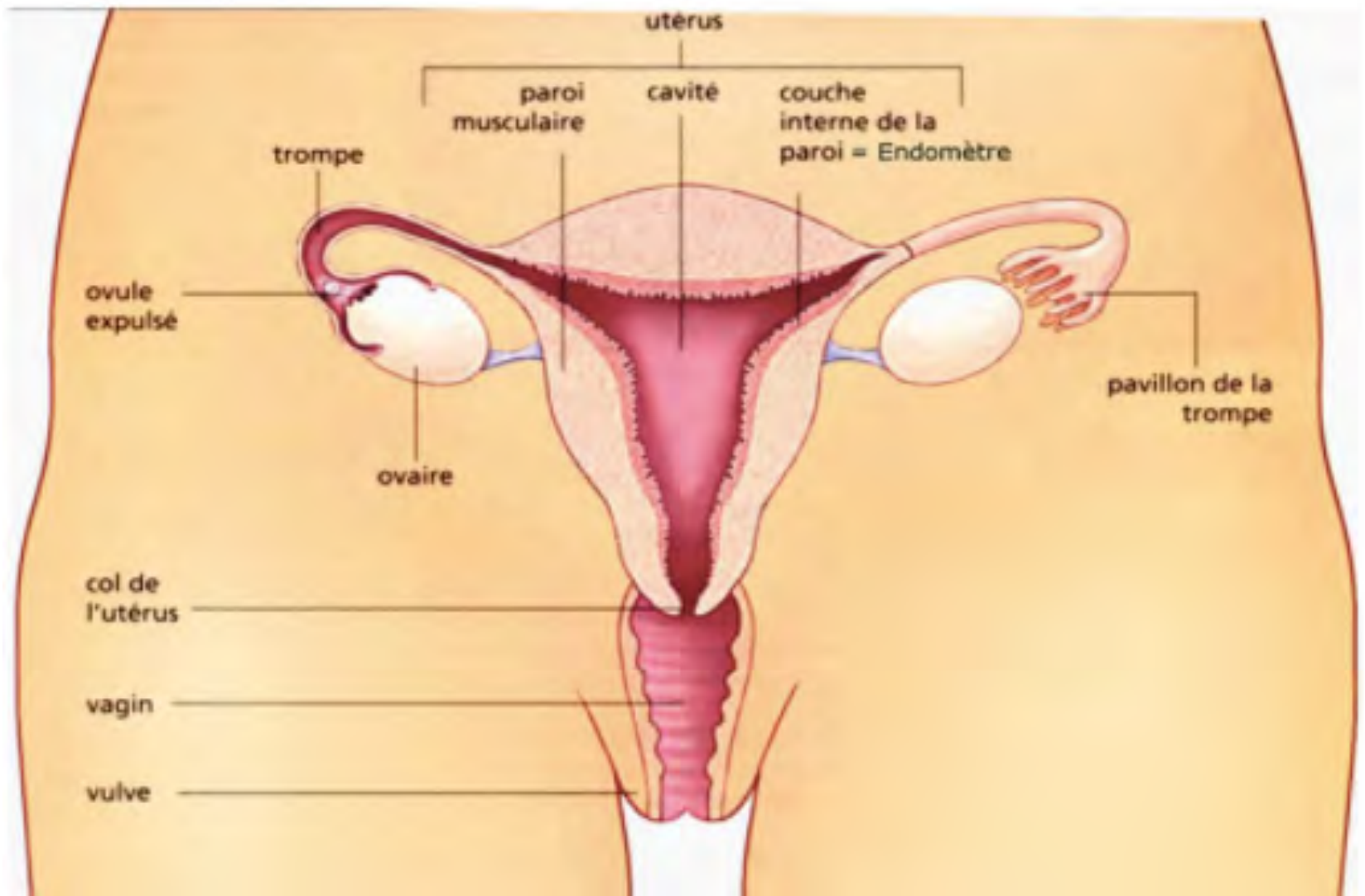

Ovaires



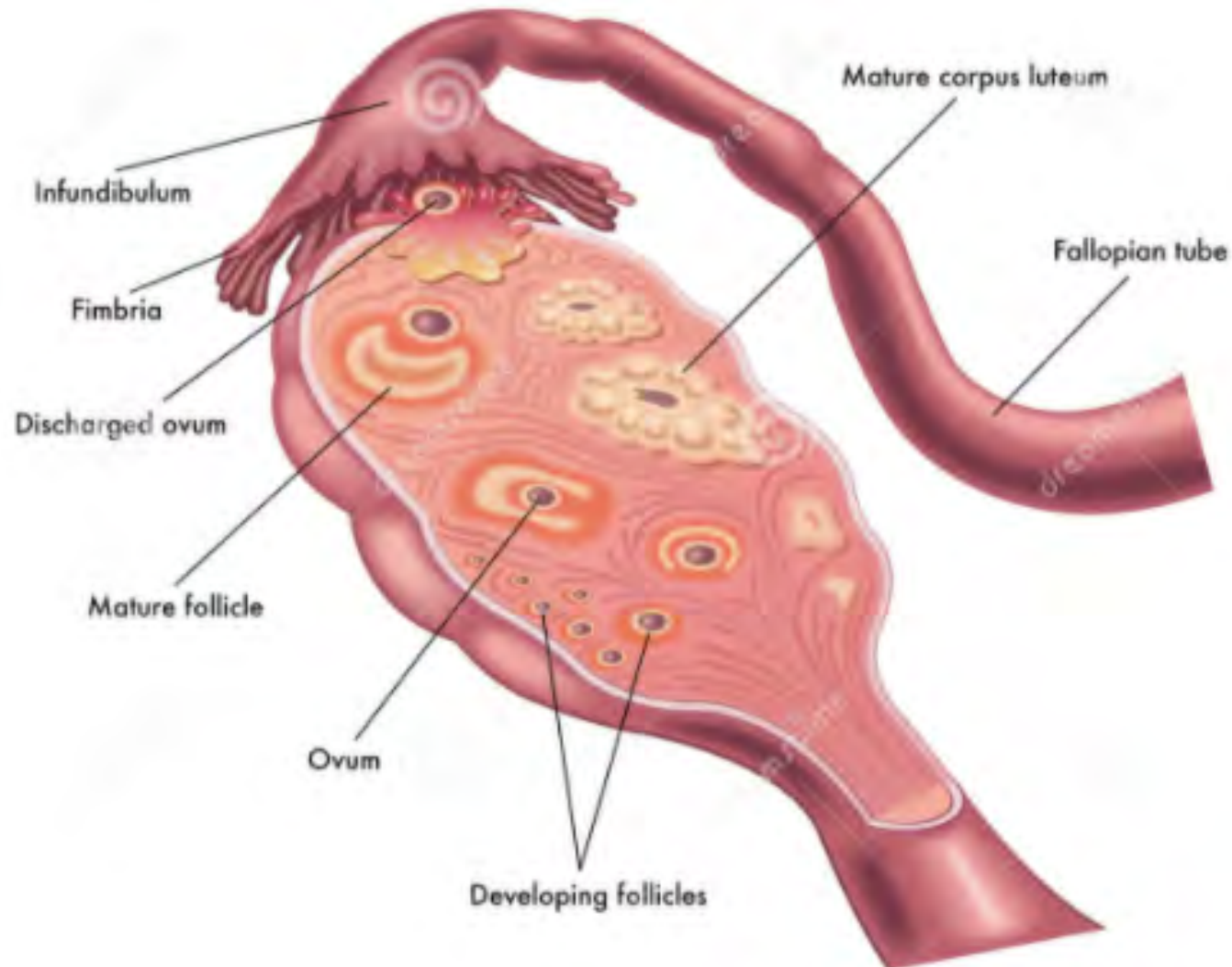

Trompes utérines



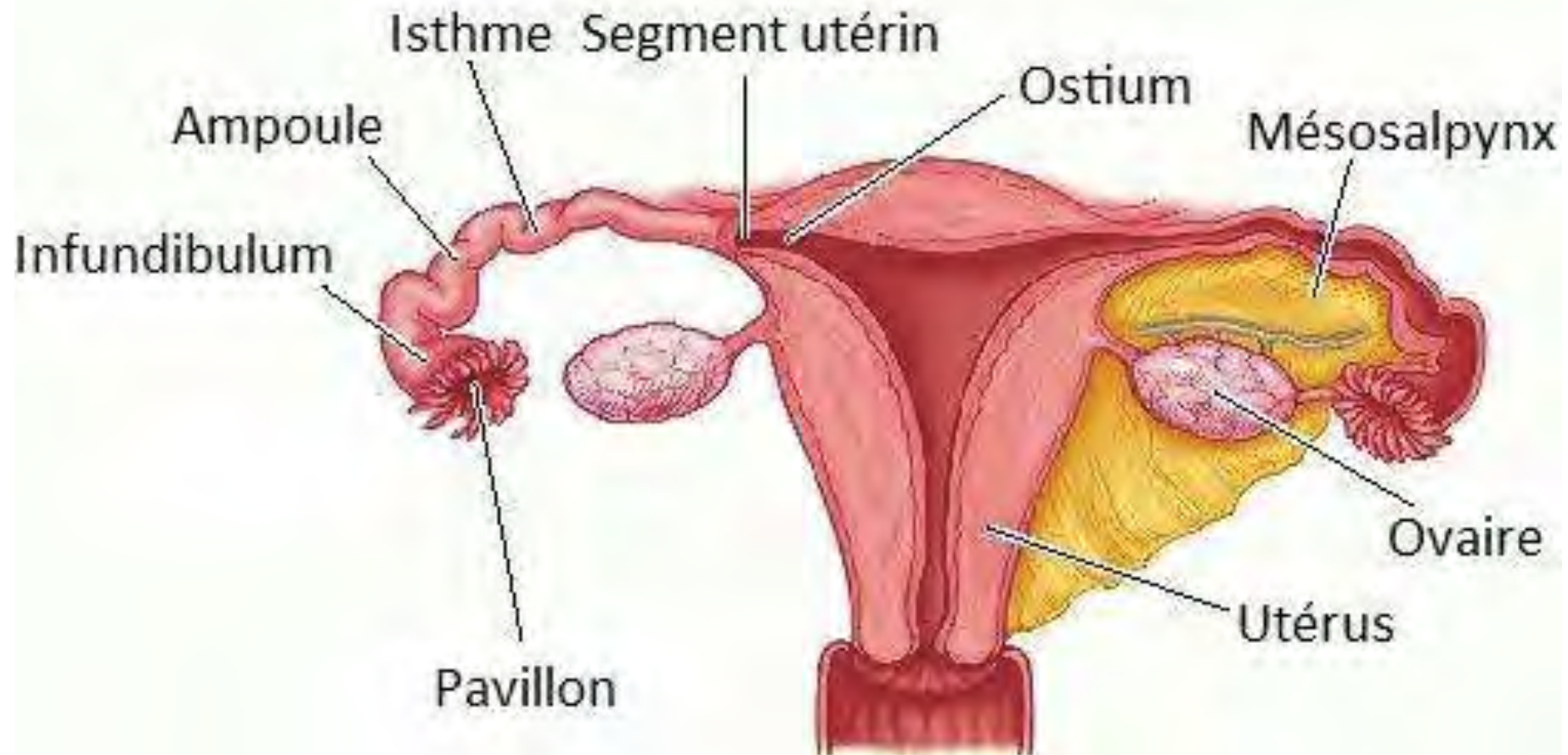

Utérus



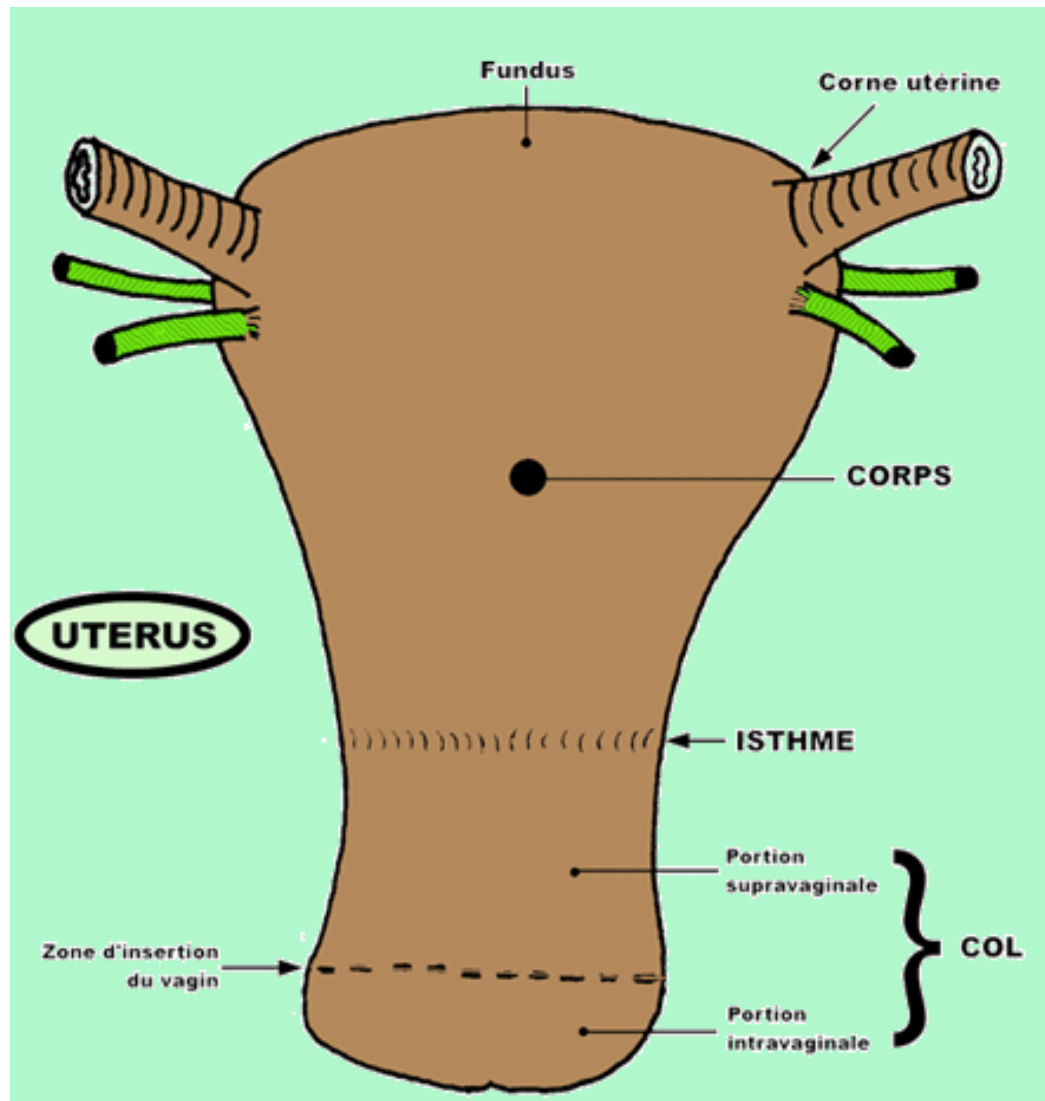

Utérus



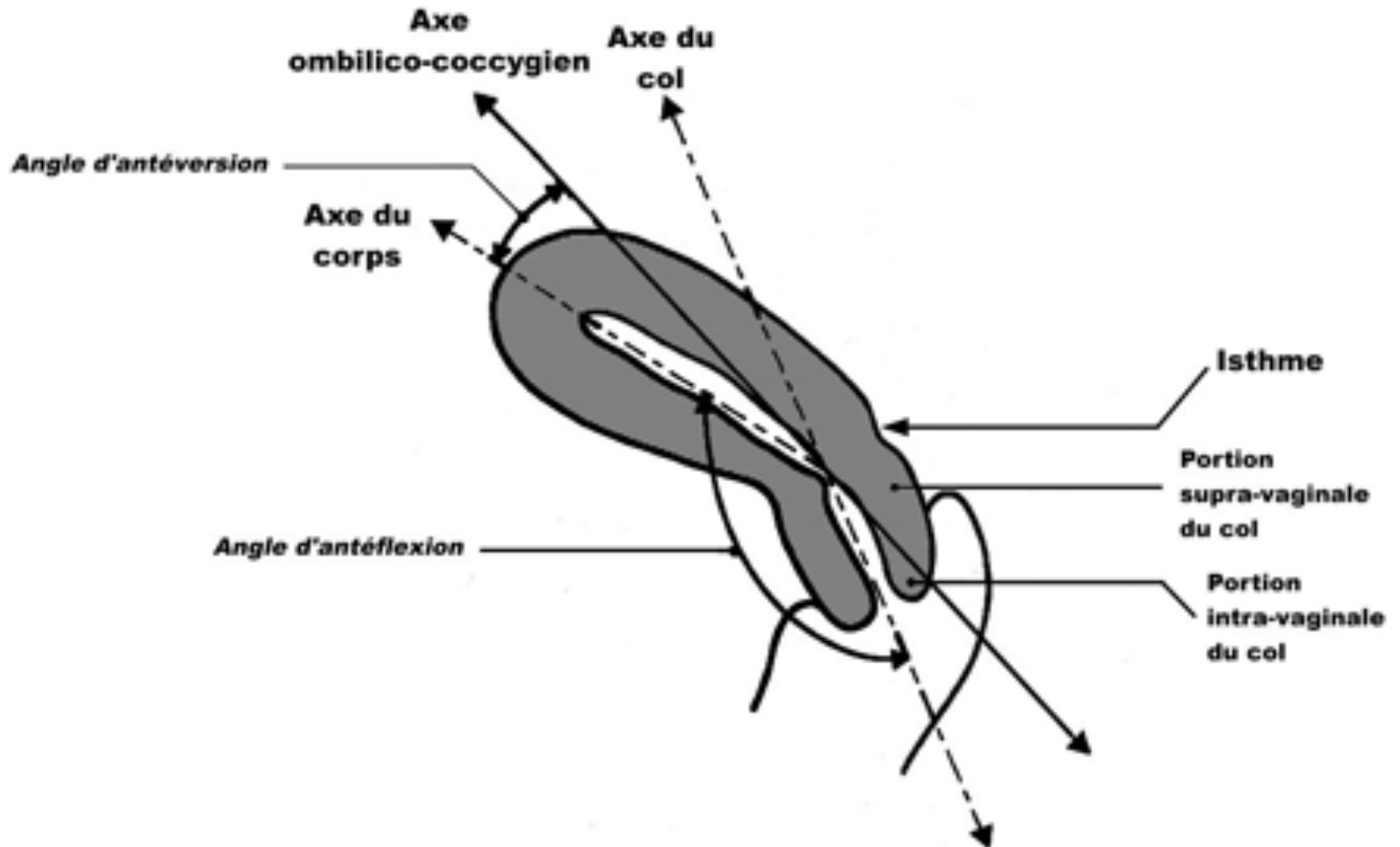

Appareil génital masculin

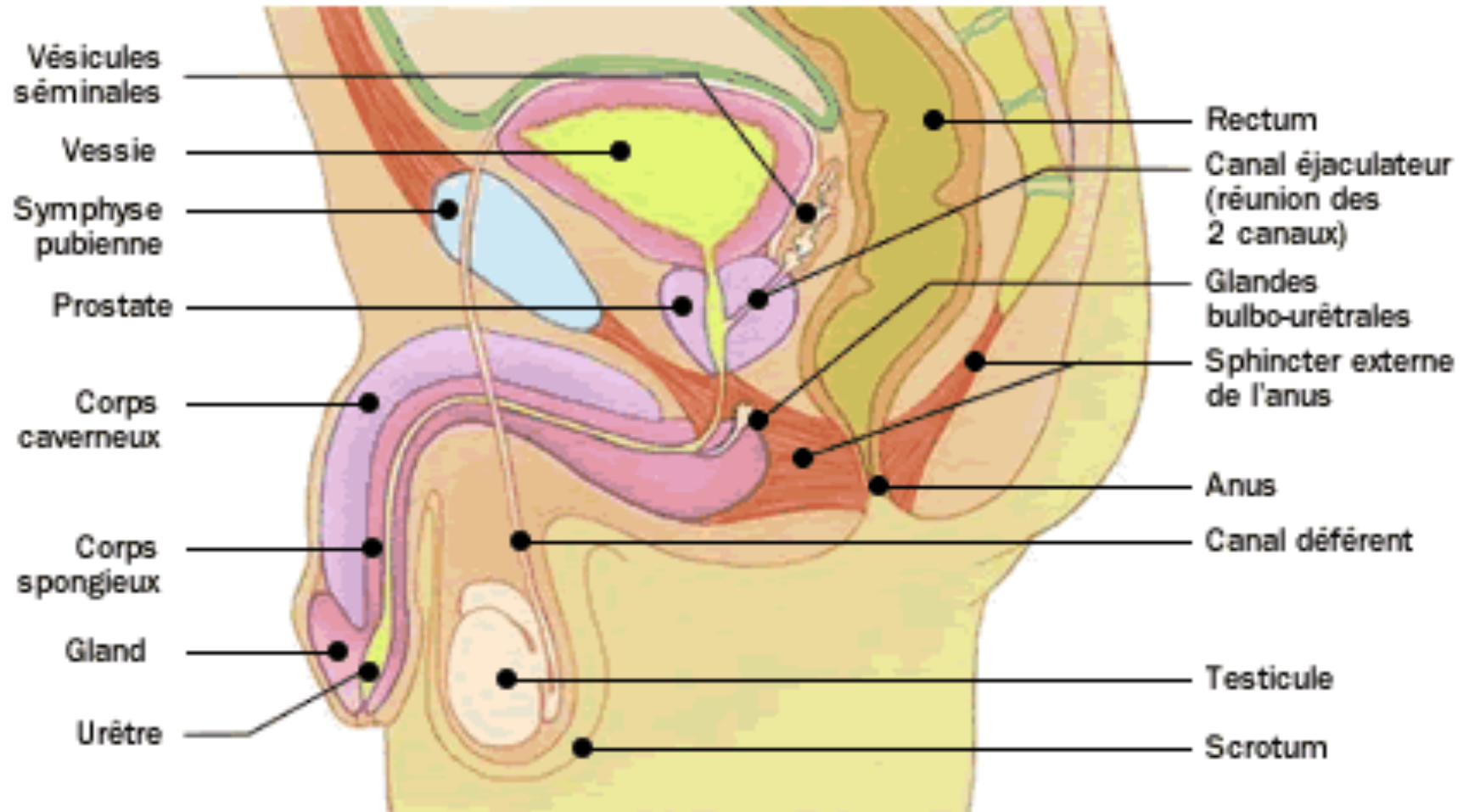

Testicules et voies spermatiques



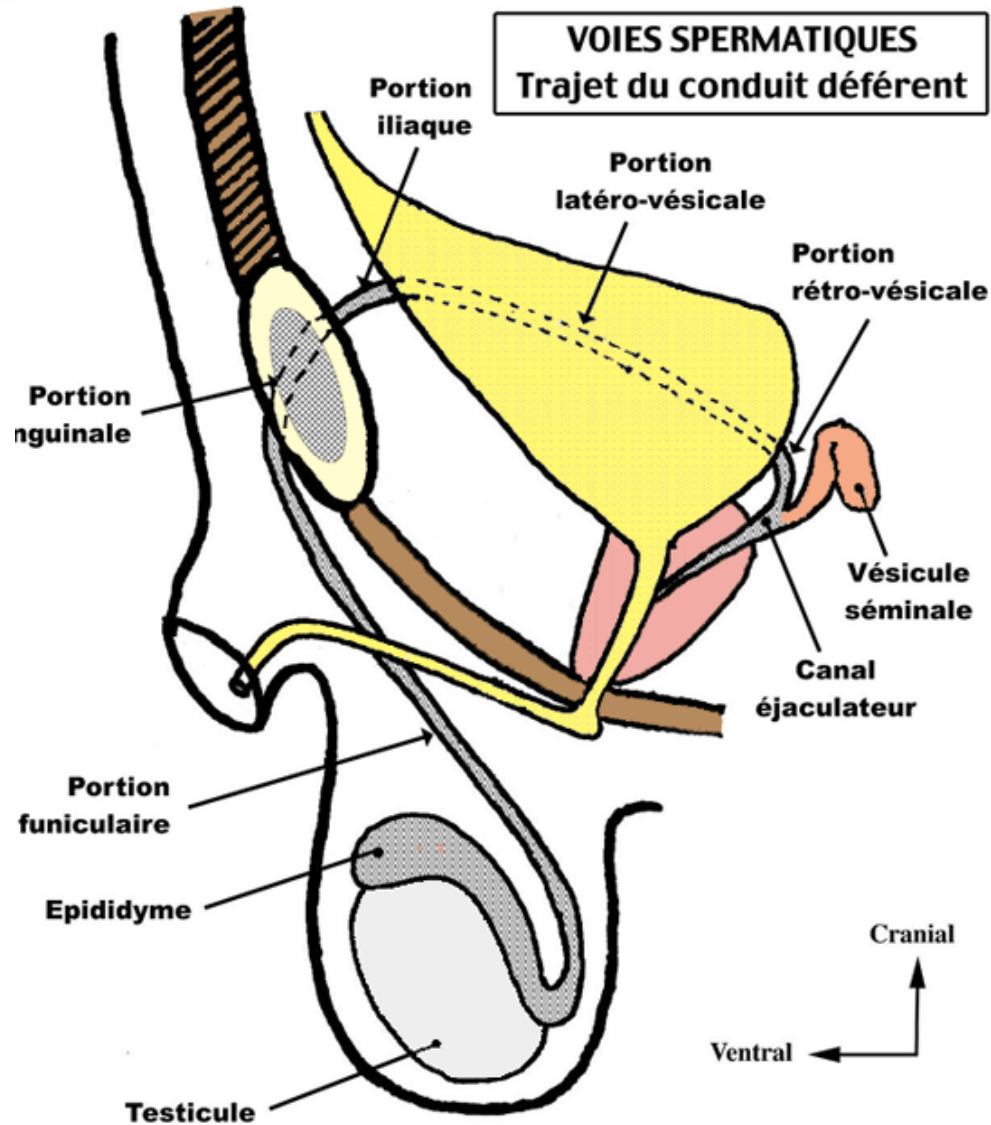

Pénis

Figure 1. Internal Structure of the Penis



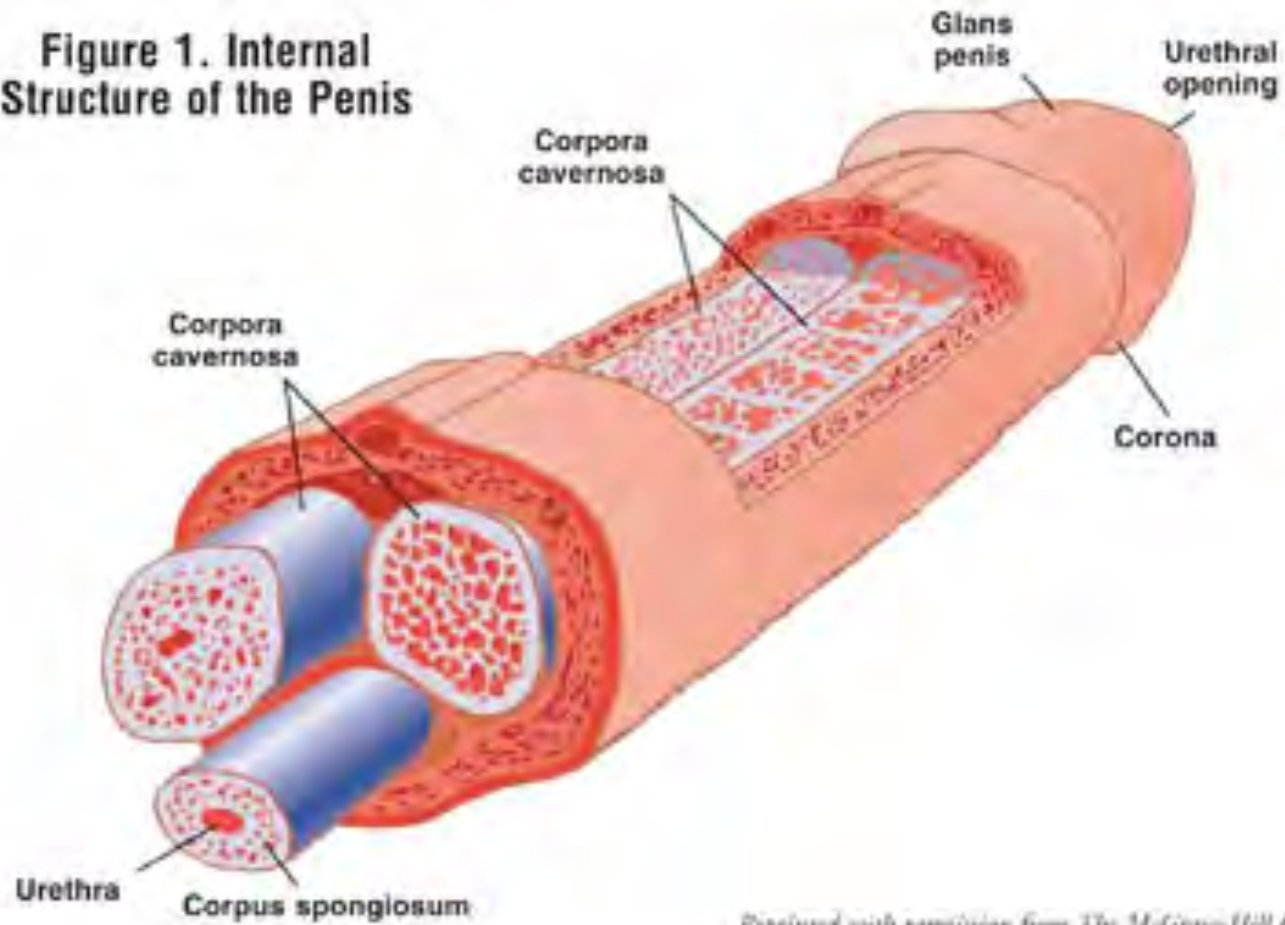

Reprinted with permission from The McGraw-Hill Companies

Pénis



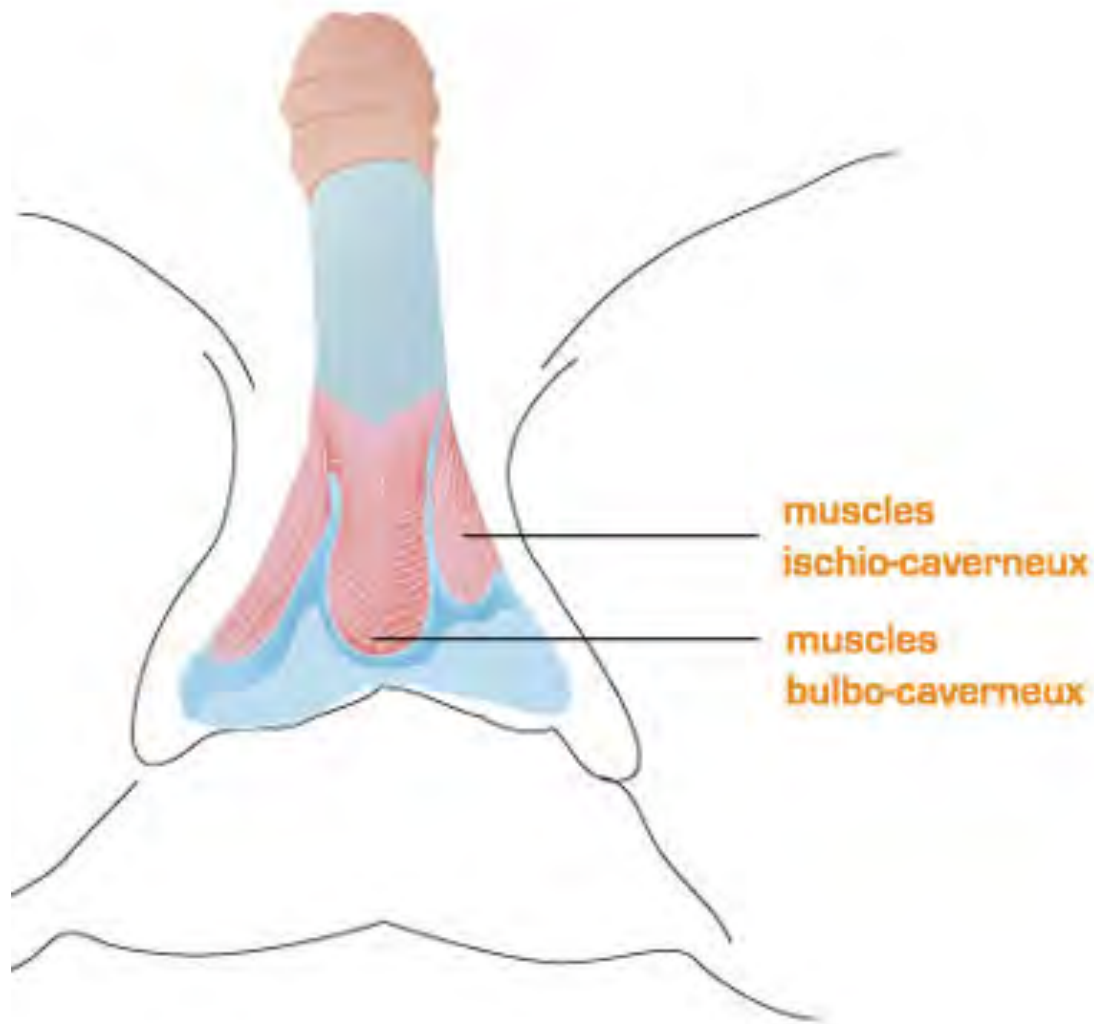

Pénis : vascularisation

